

6.9 Classwork & Evaluation

- ☐ Frontalis
- ☐ Orbicularis oculi
- ☐ Orbicularis oris
- ☐ Platysma

- ☐ Temporalis
- ☐ Occipitalis
- ☐ Masseter
- ☐ Sternocleidomastoid
- ☐ Trapezius



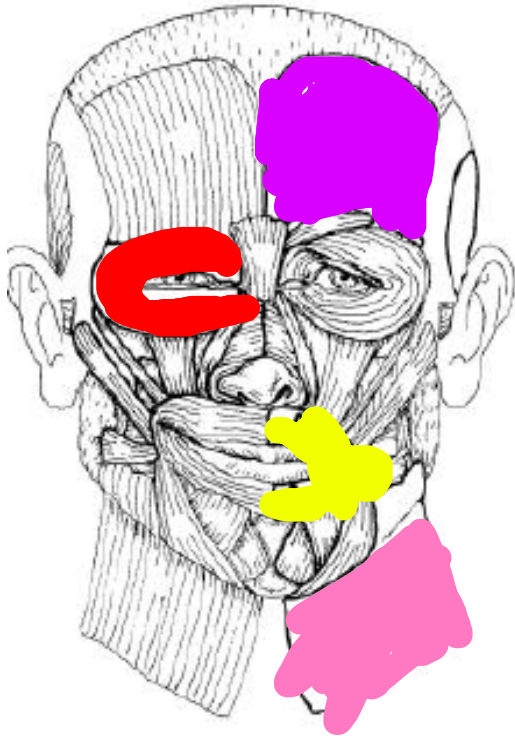

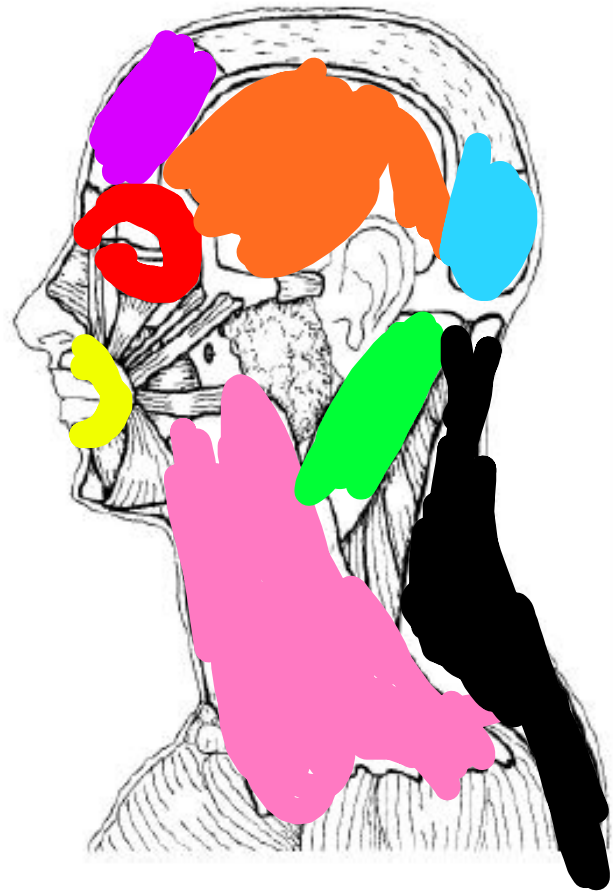

- ☐ Trapezius
- ☐ Rhomboid minor
- ☐ Rhomboid major
- ☐ Serratus anterior
- ☐ Pectoralis minor



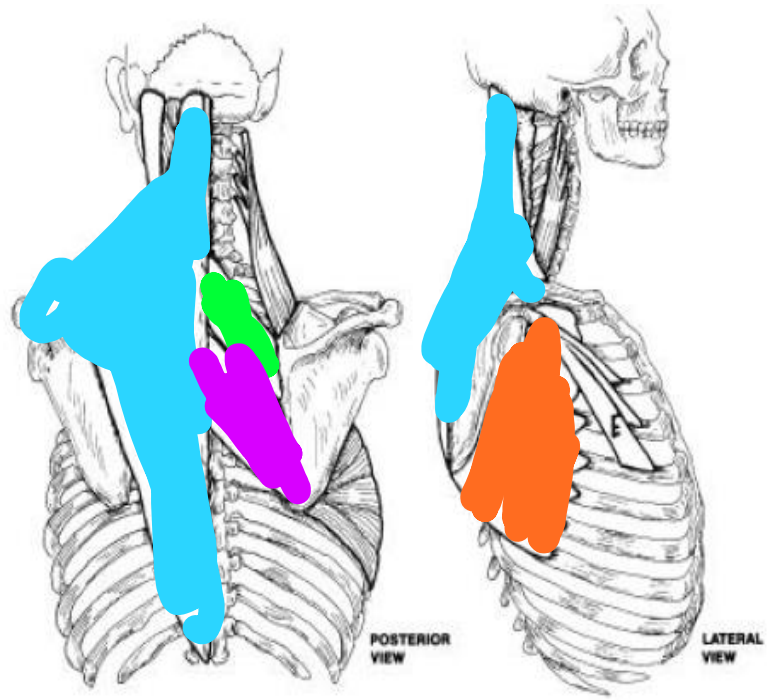

- ☐ External oblique
- ☐ Internal oblique



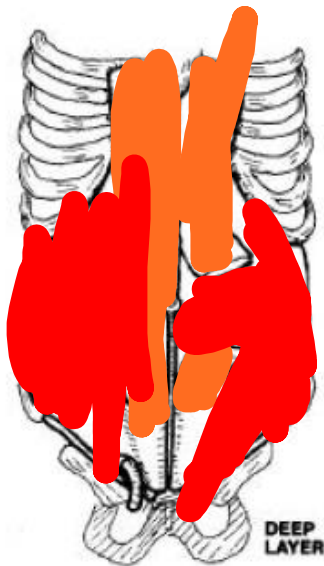

- ☐ Transverse abdominis
- ☐ Rectus abdominis



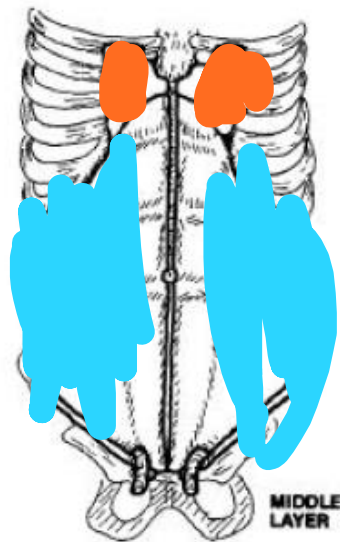

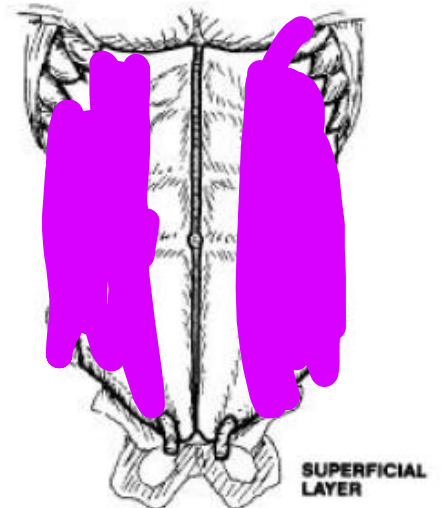

- ☐ Pectoralis major
- ☐ Deltoid
- ☐ Trapezius
- ☐ Biceps brachii
- ☐ Triceps brachii
- ☐ Latissimus dorsi
- ☐ Infraspinatus
- ☐ Teres major
- ☐ Serratus anterior



POSTERIOR VIEW
Forearm pronated



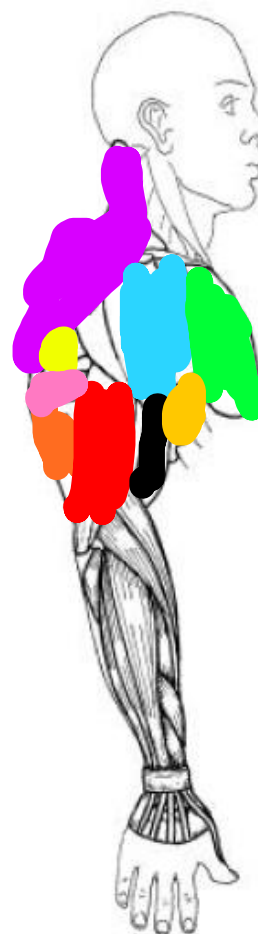

LATERAL VIEW
Forearm neutral



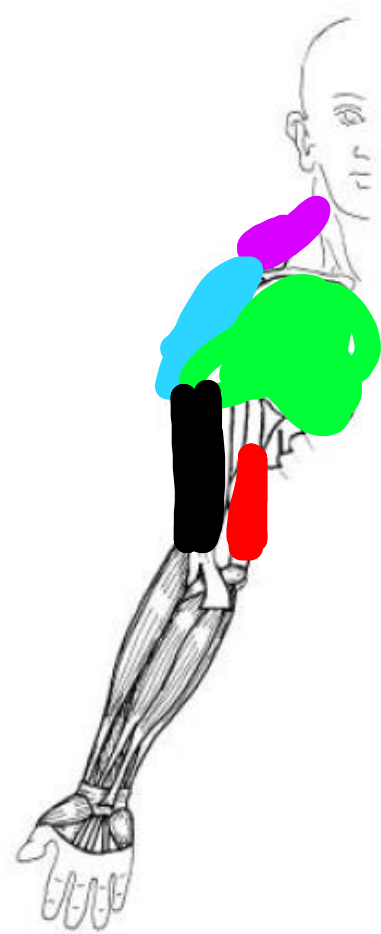

ANTERIOR VIEW
Arm rotated laterally
forearm supinated (anatomical position)

- ☐ Rectus femoris
- ☐ Vastus lateralis
- ☐ Vastus medialis
- ☐ Gluteus maximus
- ☐ Gluteus medius
- ☐ Tensor fascia latae
- ☐ Pectineus
- ☐ Adductor longus
- ☐ Gracilis
- ☐ Sartorius
- ☐ Biceps femoris
- ☐ Semitendinosus
- ☐ Semimembranosus
- ☐ Adductor magnus
- ☐ Gastrocnemius
- ☐ Tibialis anterior
- ☐ Soleus

